MD NOORUDDIN 11/12/2021 10:46:10

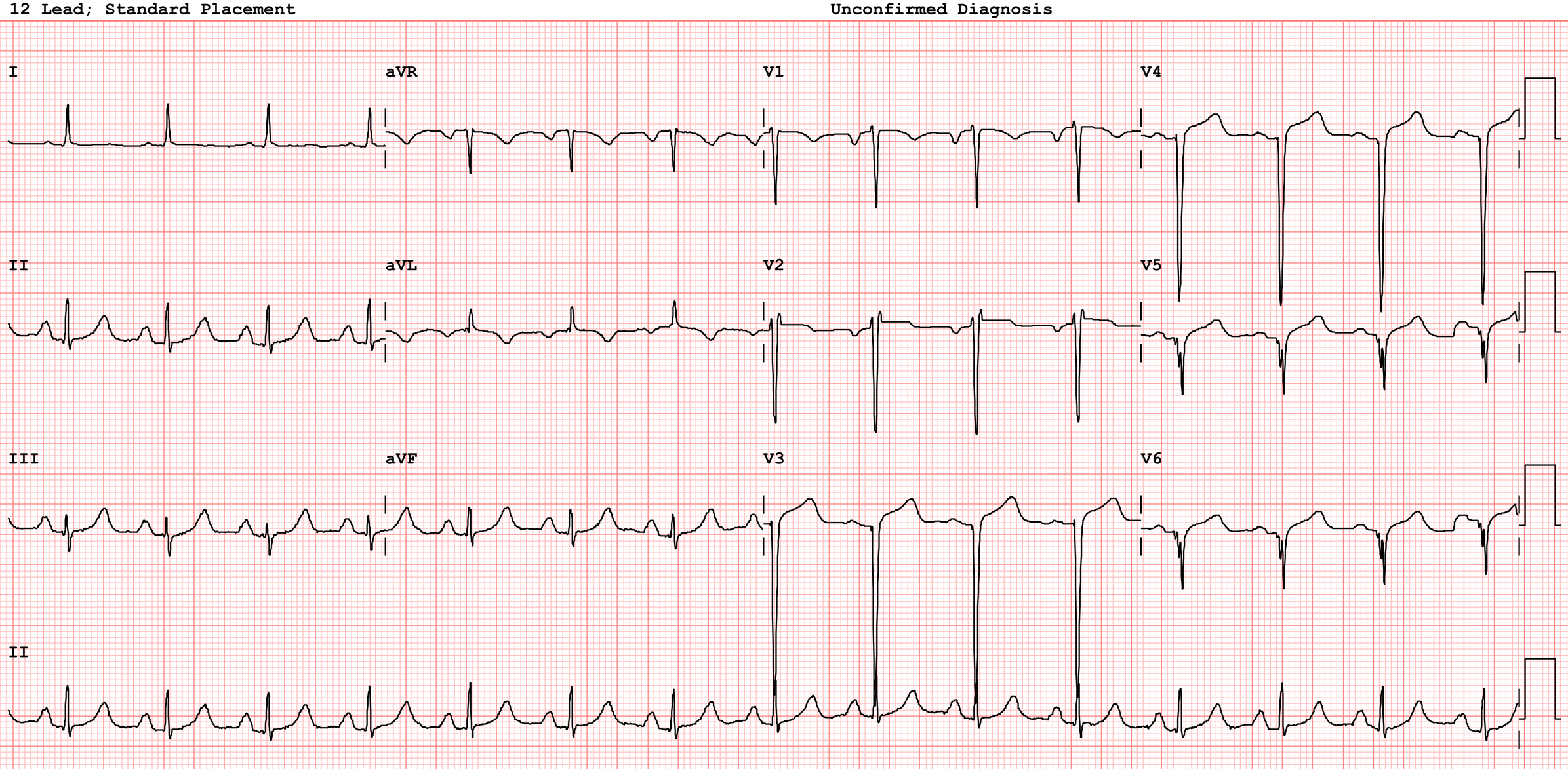
68 Years Male SRINIVASA HEART CENTRE,HNK,WGL.

Rate	89	. SINUS RHYTHM	normal P axis, V-rate 50- 99
RR	674	. PROBABLE LEFT ATRIAL ENLARGEMENT	P >50mS, <-0.10mV V1
PR	155	. LEFT VENTRICULAR HYPERTROPHY	multiple LVH criteria
QRSD	99	. LATERAL INFARCT, RECENT	Q>35, ST>.05, T neg, V5-V6 I aVL
QT	378	. ANTERIOR INFARCT, ACUTE (LAD)	ST >0.25mV, V2-V5
QTcB	460		
QTcF	431		
--AXIS--			
P	81		
QRS	24		
T	88		

- ABNORMAL ECG -

>>> Acute MI <<<

12 Lead; Standard Placement Unconfirmed Diagnosis



Device: Speed: 25 mm/sec Limb: 10 mm/mV Chest: 10.0 mm/mV F 60~ 0.15-150 Hz 100B CL? P?